Ultrasound Imaging of the Ulnar Nerve Cubital Tunnel Syndrome

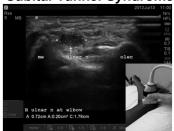

Benjamin M. Sucher, D.O., FAOCPMR-D, FAAPMR
EMG LABS of AARA
DrSucher@msn.com
North Phoenix, Mesa, Gleridale, West Phoenix

Cubital Tunnel Anatomy

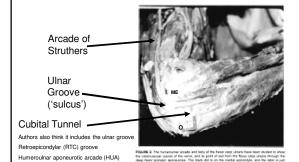

Deep forearm Flexorpronator Aponeurosis

Why Ulnar Nerve is so Vulnerable at the Elbow?

- 1. Frequent motion exposes nerve to excess mechanical force
- 2. Flexion stretches/tethers nerve against medial epicondyle
- 3. Ulnar collateral ligament bulges medially against nerve
- 4. FCU aponeurosis tightens against nerve adds to pressure
- 5. Subluxation exposes to friction against medial epicondyle
- 6. Less connective tissue protecting nerve funiculi; topography
- 7. Triceps intrusion compresses nerve and increases pressure
- 8. 'Snapping triceps' 'pushes' nerve out of the groove



Cubital Tunnel



FCU - Proximal aponeurotic compression of ulnar nerve; During elbow flexion, FCU tightens against nerve

Cubital Tunnel Snapping Triceps

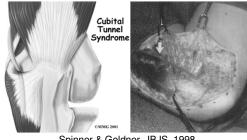

Spinner & Goldner, JBJS, 1998

Snapping Triceps Syndrome

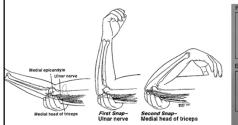



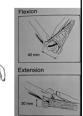

Triceps Intrusion Into the Ulnar Sulcus and Ulnar Nerve Subluxation ME Ulnar nerve Extension Tr Miller and Reinus, AJR, 2010

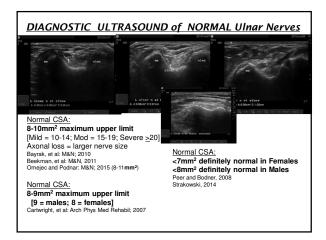

Patient H&P: 55 y/o male complains of pain, numbness and weakness in the hand for 4 months. Exam revealed intrinsic atrophy and weakness, decreased sensation in the medial hand and positive Tinel at the cubital tunnel NCS: Ulnar motor amp = 1mV (median = 10mV) Forearm NCV = 49m/s Complete CB at elbow (No response prox stim AE) Ulnar sensory response unobtainable (D5 and DUC)

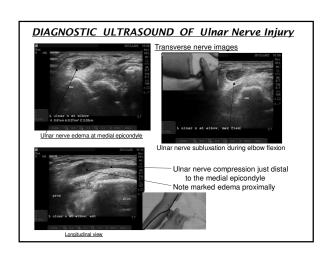

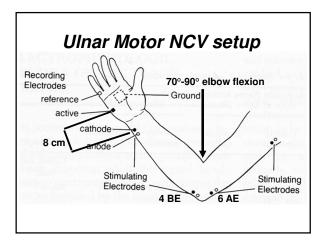

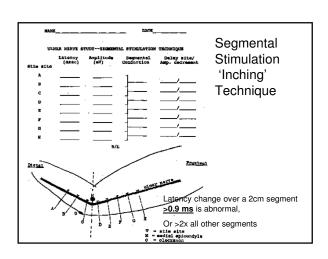

DIAGNOSTIC ULTRASOUND OF Ulnar Nerve Injury Patient H&P: 69 y/o male complains of pain, numbness and weakness in the left hand for the past several months. Exam revealed positive Tinel at the cubital tunnel NCS: Ulnar motor amp = 9mV distally to elbow 6mV proximal -30% conduction block Forearm NCV = 53m/s Across Elbow NCV = 35m/s ['moderate slowing'] Segmental ('Inching') Motor Study: Max delay (+ amp loss) at medial epicondyle and just proximal Ulnar sensory response = 7 mcv bilaterally

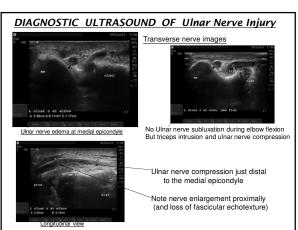

DIAGNOSTIC ULTRASOUND OF Ulnar Nerve Injury Patient H&P: 84 y/o male complains of pain, numbness and weakness in the right hand for several years. Exam revealed mild right intrinsic weakness, Tinel at the cubital tunnel NCS: Ulnar motor amp = 5mV distally to elbow 4.5mV proximal [no ulnar denervation] Forearm NCV = 51m/s Across Elbow NCV = 38m/s ['mild-moderate slowing'] Segmental ('Inching') Motor Study: Max delay just distal to medial epicondyle Ulnar sensory response = 4 mcv right [14mcv left]

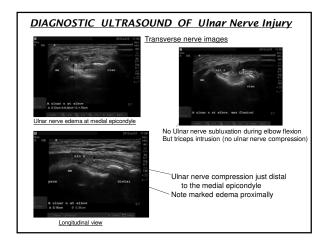

Patient H&P: 64 y/o female complains of pain and numbness in the left hand for the past several months. Exam revealed decreased sensation in the left medial hand, and a positive Tinel test at the cubital tunnel NCS: Ulnar motor amp = 13mV distally to elbow 12.9mV proximal [no ulnar denervation] Forearm NCV = 62m/s Across Elbow NCV = 55m/s ['very mild, relative slowing'] Segmental ('Inching') Motor Study: Max delay at medial epicondyle (1.2ms; all other segments .3ms) No amplitude loss Ulnar sensory response = 11 mcv left [13mcv right]

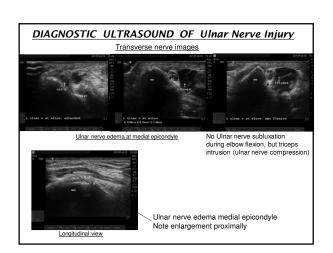

Patient H&P:

54 y/o male complains of weakness and tingling in the right hand for the past 3 months.

Exam revealed right intrinsic atrophy and weakness, and a positive Tinel test at the cubital tunnel

NCS:
Ulnar motor amp = 3.6mV distally to elbow 3.3mV proximal

Needle EMG:

2+fibs FDI

Forearm NCV = 56m/s Across Elbow NCV = 37m/s ['moderate slowing']

Segmental ('Inching') Motor Study: Max delay at medial epicondyle (1.4ms; all other segments .4-.5ms) No amplitude loss

Ulnar sensory response = 2 mcv

DIAGNOSTIC ULTRASOUND OF Ulnar Nerve Injury

Transverse nerve images

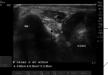

Anconeus - epitrochlearis

No Ulnar nerve subluxation during elbow flexion But triceps intrusion (ulnar nerve compression)

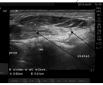

Longitudinal view

Ulnar nerve compression distal to medial epicondyle Note marked edema proximally

DIAGNOSTIC ULTRASOUND OF Ulnar Nerve Injury

Patient H&P:

48 y/o male complains of numbness/tingling in the left hand for the past 2 years. Exam revealed a positive Tinel test at the left cubital tunnel

NCS: Ulnar motor amp = 18mV distally to elbow 18mV proximal

Needle EMG: normal

Forearm NCV = 55m/s Across Elbow NCV = 45m/s ['mild slowing']

Segmental ('Inching') Motor Study: Max delay just proximal to medial epicondyle (.9ms; all other segments .3-.5ms) No amplitude loss

 $\label{eq:Ulnar sensory response = 25 mcv (28 mcv right)} \mbox{Mixed nerve latency = 7.6ms (right = 6.8ms) med-uln dif = 1.1ms left (.5ms right)}$

Ulnar nerve edema at medial epicondyle Ulnar nerve edema just proximal to the medial epicondyle Ulnar nerve edema just proximal to the medial epicondyle Note slight edema proximally

Patient H&P: 67 y/o female complains of numbness/tingling in the left hand for the past 2 months. Exam revealed a positive Tinel test at the left cubital tunnel and decreased sensation in the left medial hand NCS: Ulnar motor amp = 9mV distally to elbow 7mV proximal Forearm NCV = 53m/s Across Elbow NCV = 43m/s ['mild slowing'] Segmental ('Inching') Motor Study: Max delay at medial epicondyle (1.1ms; all other segments .3-.5ms) Amplitude loss 1.1mV across 2cm segment at medial epicondyle Ulnar sensory response = 10 mcv Mixed nerve latency = 5.8ms; med-uln dif = 1.3ms

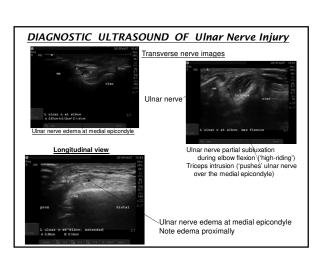

Patient H&P:

52 y/o male complains of numbness, tingling and weakness in the left hand

for the past 2 years.

Exam revealed mild left hand intrinsic atrophy and weakness, sensory loss in the left medial hand, and a positive Tinel test over the medial elbow

NCS:
Ulnar motor amp = 8.8mV distal to elbow [15mV opposite side]

Needle EMG: 2+fibs FDI (and dec recruitment)

Forearm NCV = 56m/s Across Elbow NCV = 38m/s ['moderate slowing']

Segmental ('Inching') Motor Study:

Max delay just distal to medial epicondyle (2.0ms; all other segments .3-.5ms) No amplitude loss across elbow

Ulnar sensory response = 4.6 mcv [11.9mcv opposite side] Ulnar mixed nerve latency across elbow = 8.3ms [median = 6.5ms]

DIAGNOSTIC ULTRASOUND OF Ulnar Nerve Injury Ulnar nerve

DIAGNOSTIC ULTRASOUND OF Ulnar Nerve Injury

Patient H&P:
68 y/o male complains of pain, numbness and tingling in the right medial hand for the past several years.

Exam only revealed a mild positive Tinel test over the right medial elbow

NCS:
Ulnar motor amp = 15mV (proximal and distal) [17mV opposite side]

Ulnar nerve subluxation during elbow flexion Triceps intrusion ('pushes' ulnar nerve over the medial epicondyle)

Needle EMG: Normal to FDI and FCU

Ulnar nerve,edema at medial epicondyle

Forearm NCV = 60m/s

Across Elbow NCV = 63m/s [no amplitude drop proximal to elbow]

Ulnar sensory response = 12mcv [13mcv opposite side]
Ulnar mixed nerve latency across elbow = 6.6ms [median = 6.0ms]

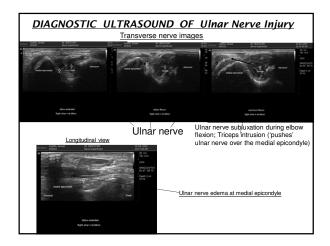

THE ELECTRODIAGNOSTIC REPORT

Report the abnormality (Interpretation):
"...mild-moderate ulnar motor slowing across the elbow, and moderate loss of response amplitude (55%) from stimulation proximal to the elbow, consistent with a focal demyelinating conduction block lesion. Low amplitude ulnar sensory response is consistent with axon loss injury"

Diagnostic ultrasound imaging (high resolution, 4-15MHz linear transducer) of the right elbow reveals moderate-marked increase in the cross-sectional area of the ulnar nerve (18mm²; normal <9mm²) at the level of the medial epicondyle (transverse imaging), and partial loss of fascicular echotexture, consistent with nerve edema. Longitudinal imaging does not reveal any significant focal narrowing or compression of the ulnar nerve, but marked increase in ulnar nerve diameter (and loss of fascicular echotexture) is noted at the level of the medial epicondyle and just proximally. Motion studies (transverse imaging) reveal ulnar nerve subluxation during elbow flexion (>90 degrees) and prominent triceps muscle intrusion into the ulnar sulcus at maximum flexion (with moderate ulnar nerve compressive effect).

Summarize with 'Impressions' or 'Conclusions':

"Ulnar mononeuropathy – localized at the elbow (medial epicondyle); consistent with cubital tunnel syndrome; moderate, electrically"

DIAGNOSTIC ULTRASOUND - Triceps STRESS Test Transverse nerve images							
arrant ha							
ellow extended Left ulser n at ellow	maximum flexion Left share sat elbow	maximum finition instrumble contract. Left where is at observe					
Longitudinal view	Ulnar nerve	Ulnar nerve; Triceps intrusion, and mild nerve compression, worse with stress test during isometric contraction					
===	Si S	—Compression distally (cubital tunnel)					
ethne admindel Left olser is at allows	allow extended with class at a filter	Ulnar nerve edema at medial epicondyle					

Patient H&P:
75 y/o male complains of pain, numbness and tingling in the left medial hand for the past year. He admits to leaning heavily on his elbow frequently.

Exam revealed intrinsic atrophy and weakness, positive Tinel at medial elbow

NCS: Ulnar motor amp = 6.3mV (4.8mV proximal; mild CB) [9.5mV opposite side]

Needle EMG: 1+ fibs FDI Neurogenic firing

Forearm NCV = 53m/s

Across Elbow NCV = 36m/s [24% amplitude drop proximal to elbow]
Segmental ('inching') – max delay just distal to ME at cubital tunnel [1.3ms delay; other segments .3-.7ms]

Ulnar sensory response = 4mcv

Treatment Implications

Multi-faceted:

- 1. Avoid excessive elbow flexion (tape or brace into extension at night)
- 2. Avoid external pressure to medial elbow (padded sleeve for daytime use)
- ${\it 3. Avoid repetitive flexion-extension activities (`friction neuritis')}\\$
- 4. Discontinue triceps strengthening (no 'bulk-building')
- 5. Steroid injection (due to edema), just proximal to medial epicondyle
- 6. Surgery decompression/release, transposition, muscle resection, osteotomy?
- 7. Consider Botox injections??

Rampen, M&N 2011; Spinner, JBJS, 1998

Ultrasound Imaging of the Ulnar Nerve At the Wrist

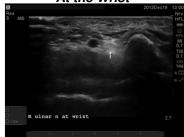

Benjamin M. Sucher, D.O., FAOCPMR-D, FAAPMR

EMG LABs of AARA

DrSucher@msn.com
North Phoenix, Mesa, Glendale, West Phoenix

Patient H&P: 44 y/o male complains of right hand pain, numbness and tingling, involving the medial hand and digit #s 4-5 , for the past year, worse with gripping activity.

Exam revealed positive Tinel over the right medial wrist and decreased sensation in the right medial hand.

NCS:
Ulnar motor amp to ADM = 13mV [No slowing or block at elbow]
Ulnar motor amp to FDI = 9.4mV palmar stim; 8.8mV wrist stim
[No conduction block]

Ulnar sensory response to D5 = 4mcv [opposite side = 13mcv] Dorsal Ulnar Cutaneous response = 6 mcv bilaterally

Needle EMG:

Ultrasound Imaging of the Ulnar Nerve At the Wrist

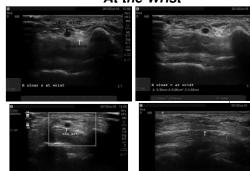

DIAGNOSTIC ULTRASOUND OF Ulnar Nerve Injury

Patient H&P:

81 y/o female complains of right hand pain and weakness, for the past several years, worse with gripping activity.

Exam revealed prominent atrophy in the right hand $1^{\rm st}$ web space and moderate

NCS:
Ulnar motor amp to R ADM = 6.5mV [No slowing or block at elbow]; 9.1mV left
Ulnar motor amp to FDI = 4.2mV palmar stim; 2.4mV wrist stim
[moderate conduction block; 43% amplitude loss]

Ulnar sensory response to D5 = 9.2mcv [opposite side = 8.9mcv]

Needle EMG: 2+ fibs and neurogenic firing in FDI; normal ADM, FCU, OP, EDC, FPL, etc.

Ultrasound Imaging of the Ulnar Nerve At the Wrist

Key References:

- 1. Strakowski JA: Ultrasound Evaluation of Focal Neuropathies: Correlation with Electrodiagnosis. New York, Demos Medical Publishing, 2014.
- 2. Walker FO and Cartwright MS: Neuromuscular Ultrasound. Philadelphia, Elsevier Saunders. 2011
- 3. Peer S and Bodner G: High-Resolution Sonography of the Peripheral Nervous System, 2nd Ed. Berlin, Springer-Verlag, 2008
- 4. Ahuja AT: Diagnostic and Surgical Imaging Anatomy Ultrasound. Salt Lake City, Amirys. 2007
- 3. Jacobson JA: Fundamentals of Musculoskeletal Ultrasound. Philadelphia, Saunders, 2012.

References:

- Bodner G: Nerve compression syndromes. In: Peer S and Bodner G: High-Resolution Sonography of the Peripheral Nervous System. Springer-Verlag, Berlin. 2008, pp. 71-122.
- Strakowski JA: Ultrasound evaluation of Focal Neuropathies: Correlation with Electrodiagnosis. Demosmedical, New York, 2014.
- Electrodiagnosis. Demosmedical, New York, 2014.

 Van Den Berg PJ, Pompe SM, Beekman R, and Visser LH: Sonographic incidence of ulnar nerve subluxation and its associated clinical and electrodiagnostic characteristics. Muscle & Nerve 2013;47:849-855.

 Park G-Y, Kim J-M, and Lee S-M: The ultrasonographic and electrodiagnositc findings of ulnar neuropathy at the elbow. Arch Phys Med Rehabil 2004;85:1000-1005.
- Bathala L, Kumar P, Kumar K, and Visser LH: Ultrasonographic cross-sectional area normal values of the ulnar nerve along its course in the arm with electrophysiological correlations in 100 Asian subjects. Muscle & Nerve 2013;47:673-676.
- O'Hara JJ and Stone JH: Ulnar nerve compression at the elbow caused by a prominent medial head of the triceps and and anconeus epitrochlearis muscle. The Journal of Hand Surgery. 1996;21:133-135.
- Bayrak AO, Bayrak IK and Turker H, et al; Ultrasonography in patients with ulnar neuropathy at the elbow: Comparison of cross-sectional area and swelling ratio with electrophysiological severity. Muscle & Nerve 2010;41:661-666

References (cont):

- Griffith JF and Paunipagar BK: Ulnar nerve. In: Ahuja AT, Antonio GE, Griffith JF, et al: Diagnostic and Surgical Imaging Anatomy Ultrasound. Amirsys, Salt Lake City. 2007, pp.VI 158-167.
- Cartwright MS: Ultrasound of focal neuropathies. In: Walker FO and Cartwright MS: Neuromuscular Ultrasound. Elsevier Saunders, Philadelphia. 2011, pp.72-90.
- Beekman R, Visser LH, and Verhagen WI: Ultrasonography in ulnar neuropathy at the elbow: A critical review. Muscle & Nerve 2011;43:627-635.
- 11. Cartwright MS Shin HW, Passmore LV, and Walker FO: Ultrasonographic findings of the normal ulnar nerve in adults. Arch Phys Med Rehabil. 2007;88:394-396.
- Yoon JS, Walker FO, and Cartwright MS: Ultrasonographic swelling ratio in the diagnosis of ulnar neuropathy at the elbow. Muscle & Nerve 2008;38:1231-1235.
- 13. Shaker Ali, et al: Which motor nerve conduction study is best in ulnar neuropathy at the elbow? Muscle & Nerve 2004;29: 585-590.
- 14. Spinner RJ and Goldner RD: Snapping of the medial head of the triceps and recurrent dislocation of the ulnar nerve. JBJS 1998;80-A:239-247.

References (cont):

- 15. Miller TT and Reinus WR: Nerve entrapment syndromes of the elbow, forearm, and wrist. Am J Roentgen 2010;195:585-594.
- Campbell, William et al: Short Segment Incremental Studies in the evaluation of Ulnar Neuropathy at the Elbow: Muscle and Nerve 1992; 15:1050-1054.
- Campbell, W et al: Variations in Anatomy of the Ulnar Nerve at the Cubital Tunnel: Pitfalls in the Diagnosis of the Ulnar Neuropathy at the Elbow. Muscle & Nerve 1991:14:733-738.
- Oh SJ: Clinical Electromyography, Nerve Conduction Studies, 3rd edition, LWW 2003
- Debase Zeki et al; New Near-Nerve needle Nerve Conduction Technique: Differentiating Epicondylar from Cubital Tunnel Ulnar Neuropathy: Muscle & Nerve 1999;22: 718-723.
- Rampen AJJ, Wirtz PW, and Tavy DLJ: Ultrasound-guided steroid injection to treat mild ulnar neuropathy at the elbow. Muscle & Nerve 2011;44:128-130.
- Omejec G and Podnar S: Normative values for short-segment nerve conduction studies and ultrasonography of the ulnar nerve at the elbow. Muscle & Nerve 2015;51:370-371.

•			
,			